

In the name of God

The Urogenital system

The kidneys

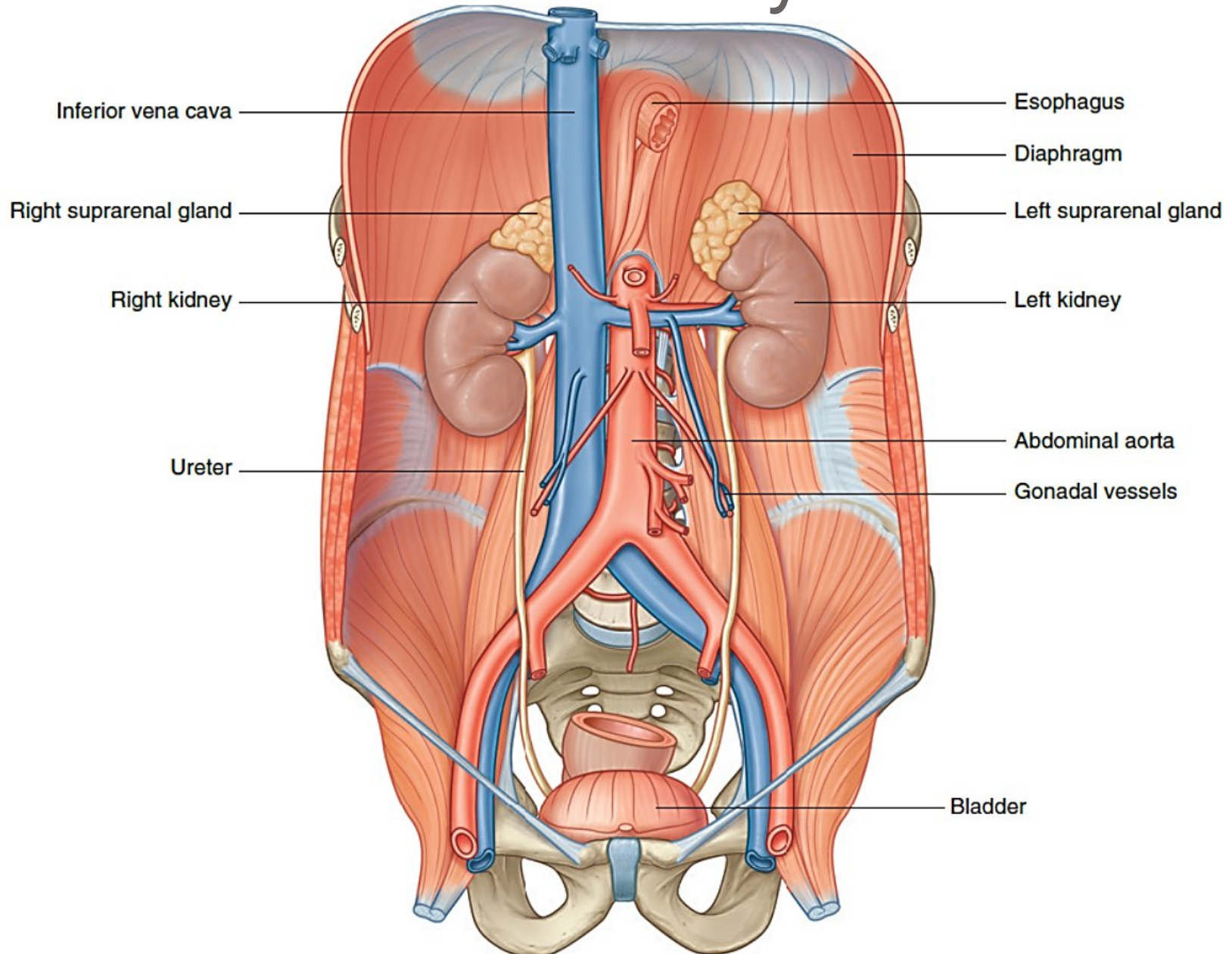

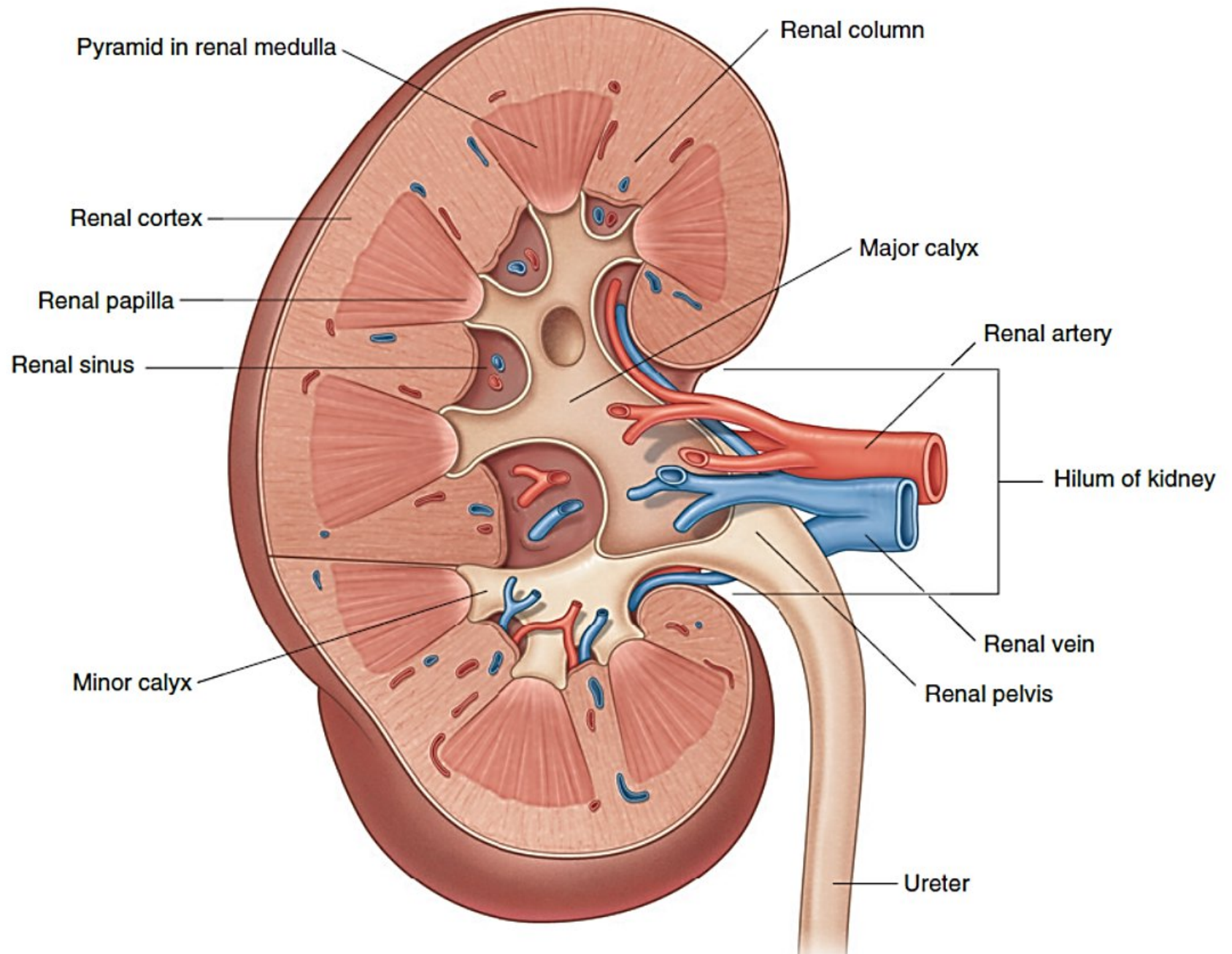

Ureter



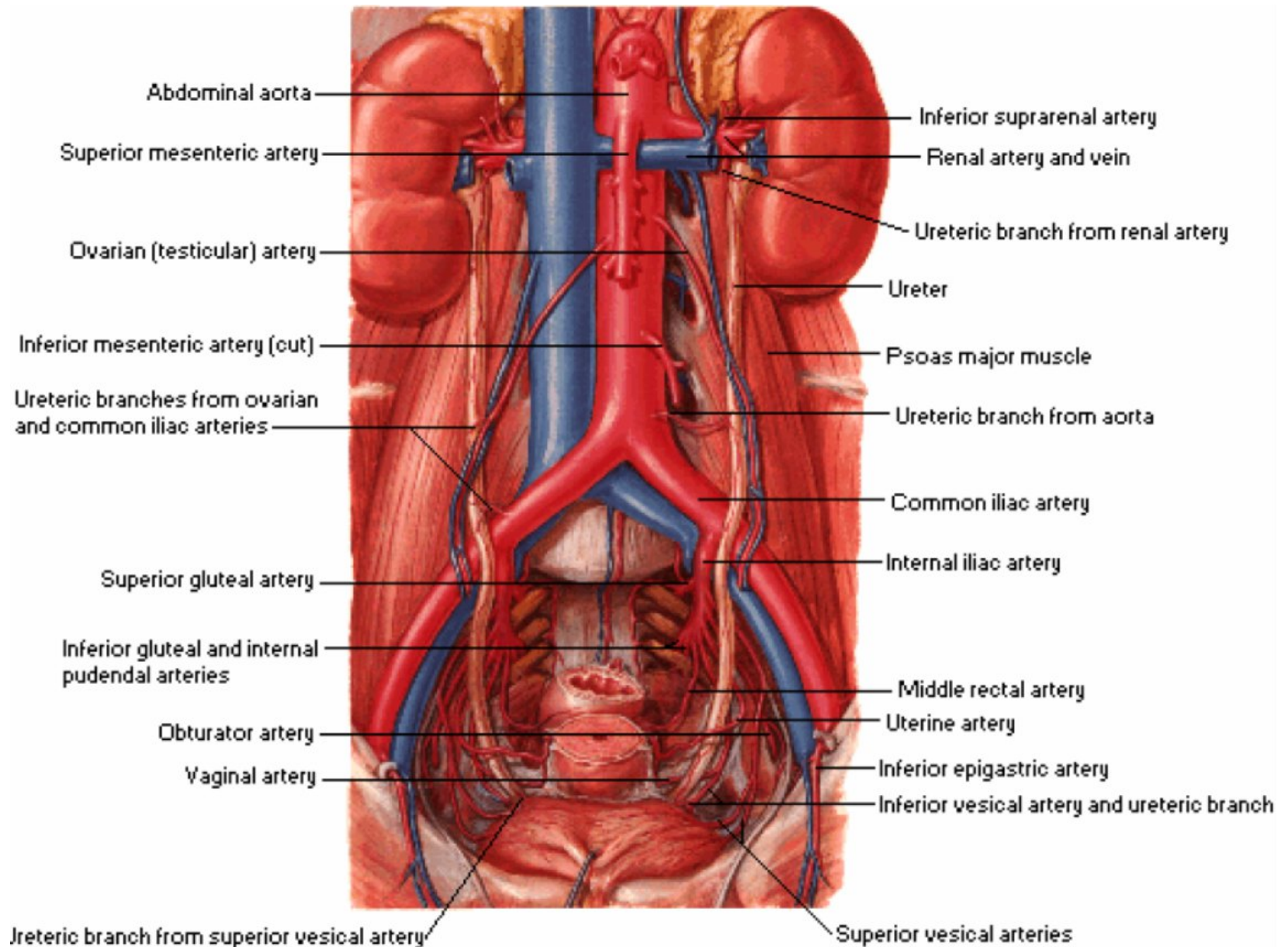

Urinary bladder



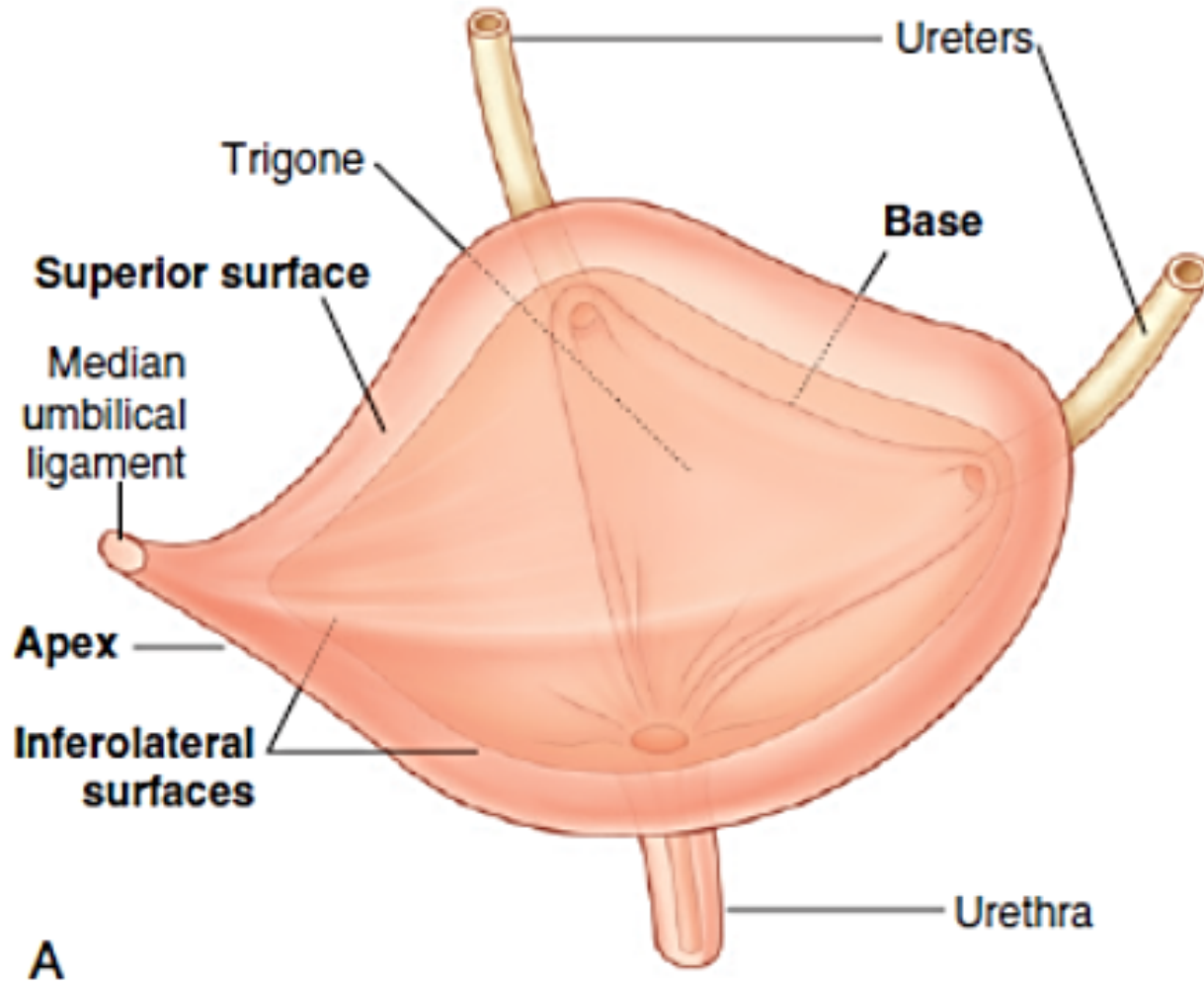

Urinary bladder

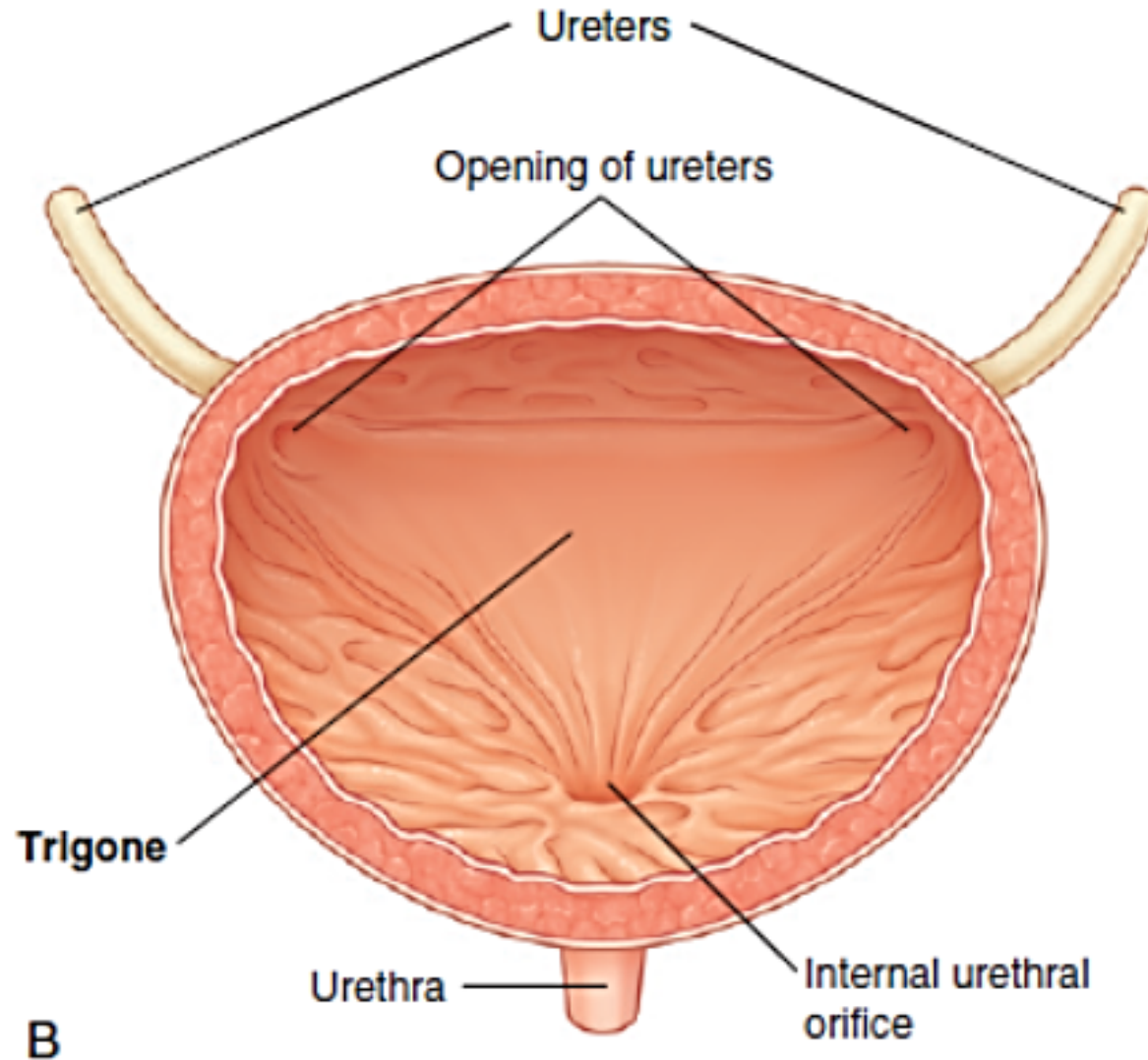

Urethra in male



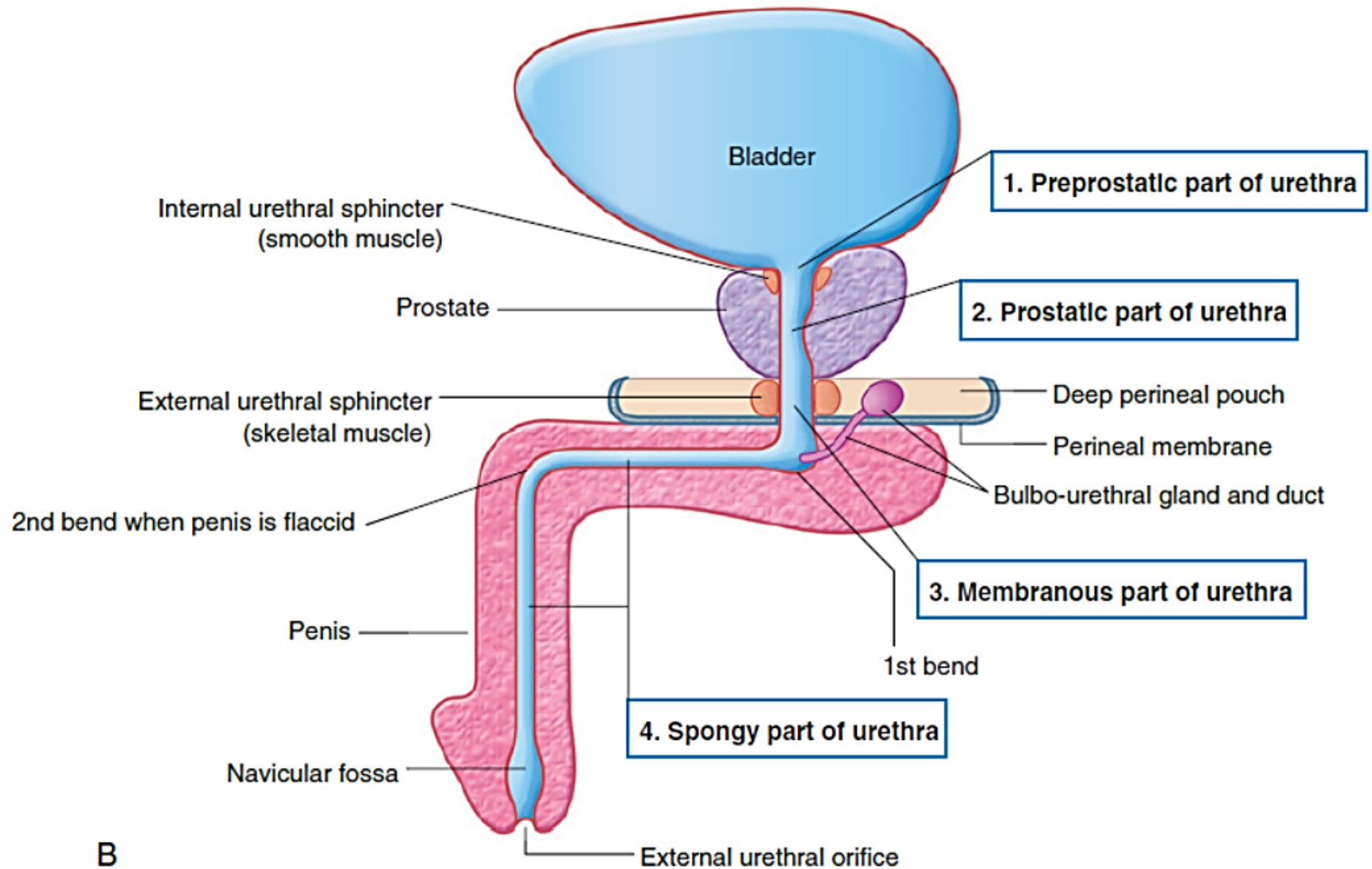

Pelvic Viscera and Perineum of Male

Midsagittal Section

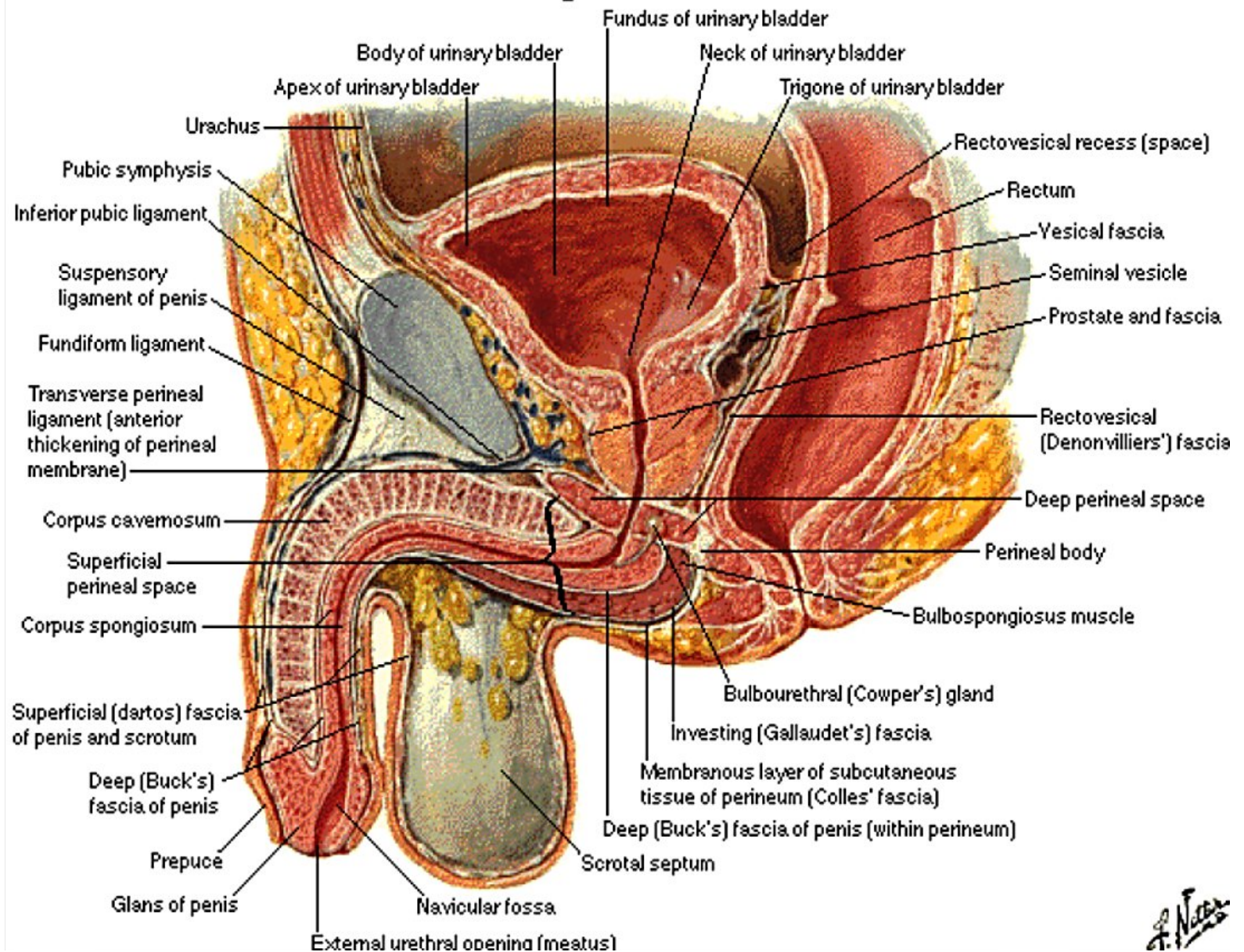

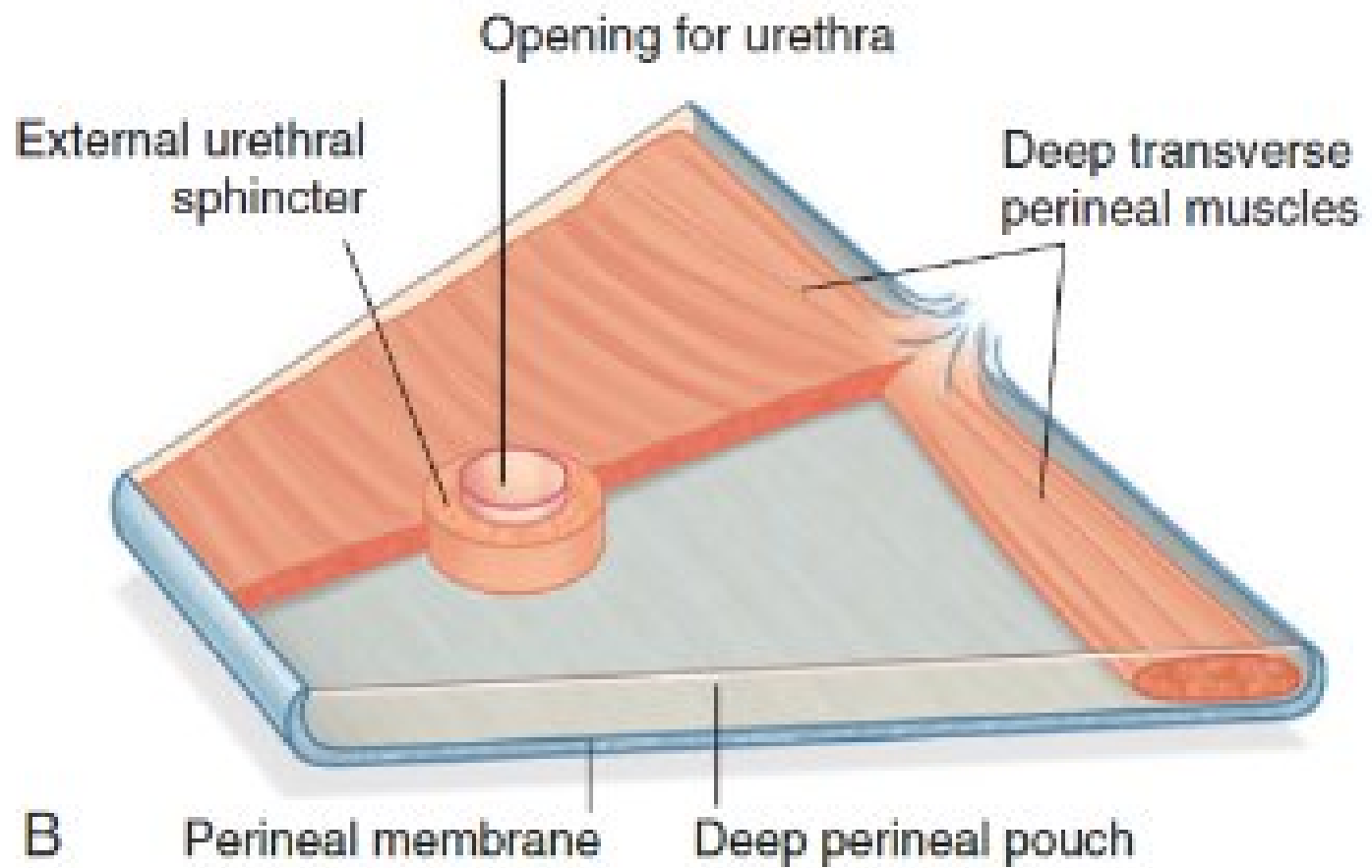

Testes



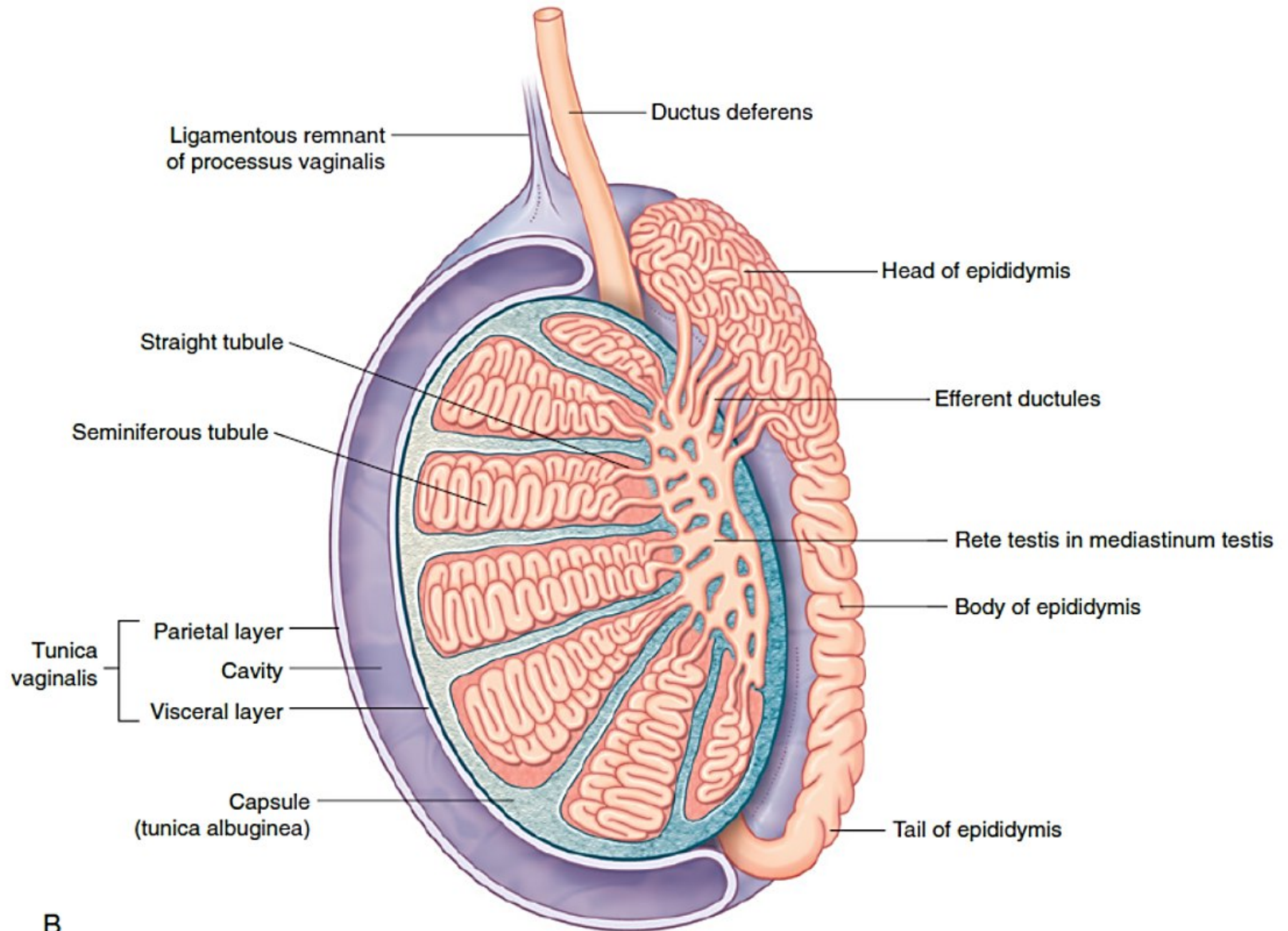

Scrotum

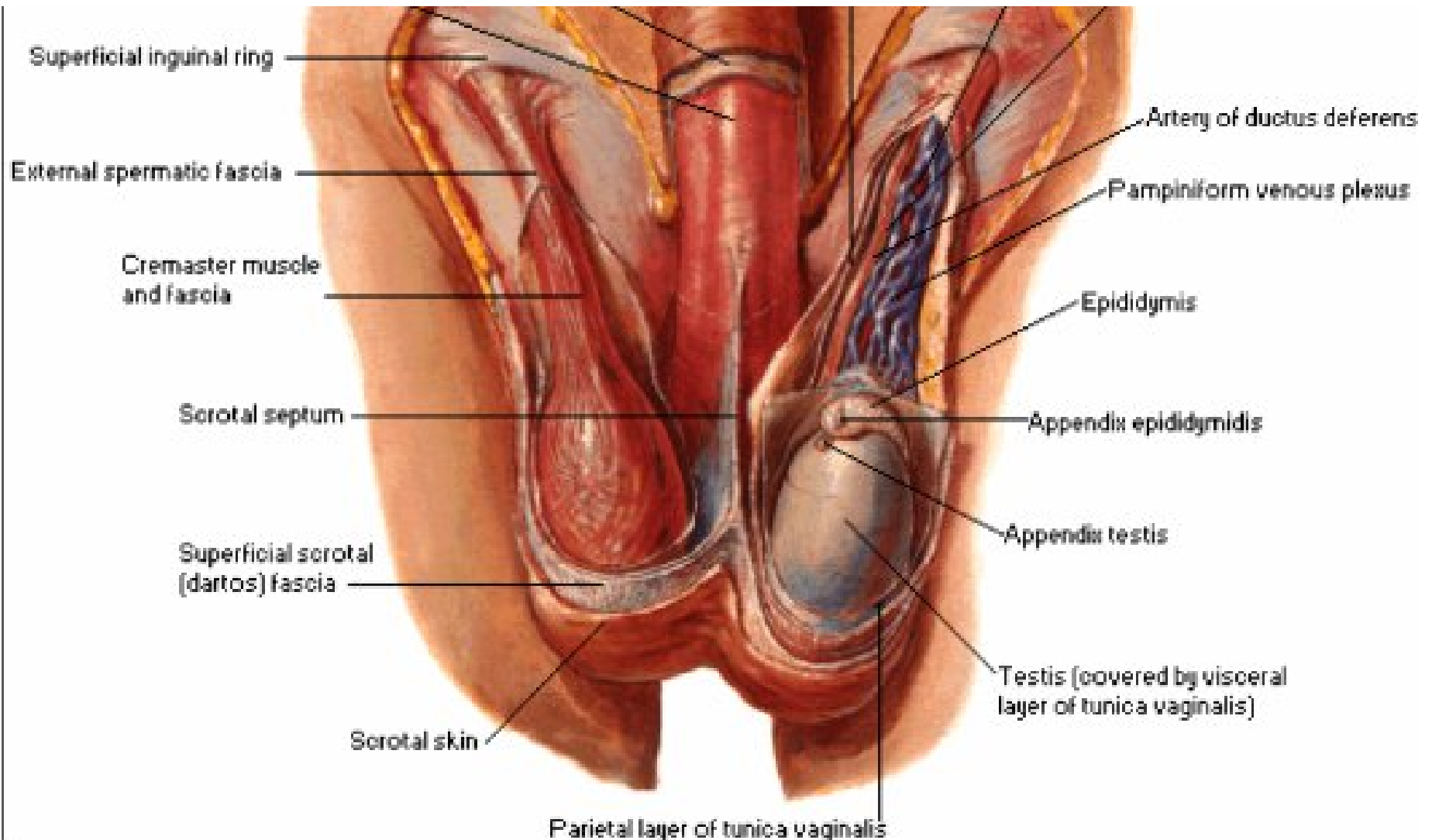

Vas deferens

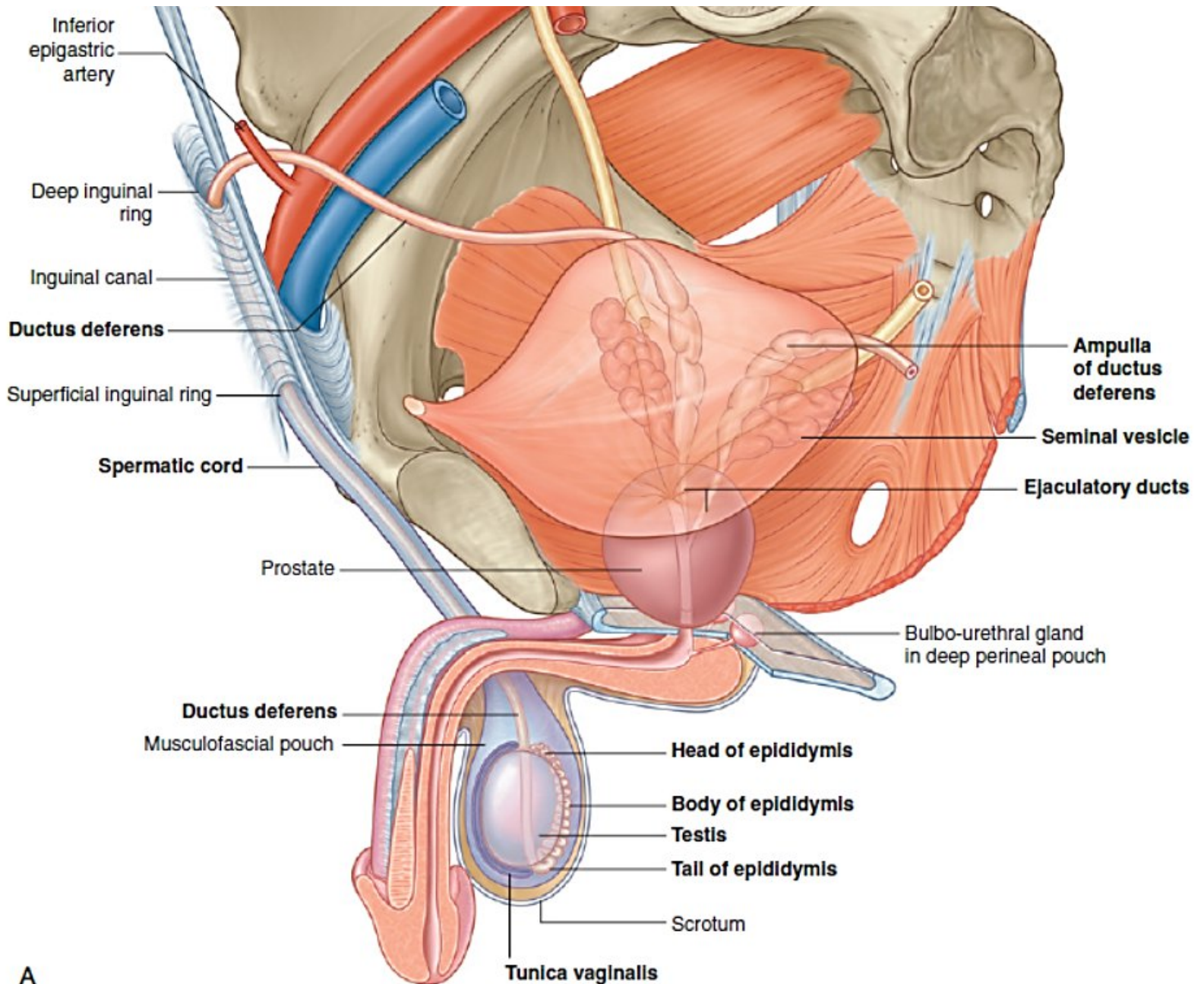

Seminal vesicles

Posterior View



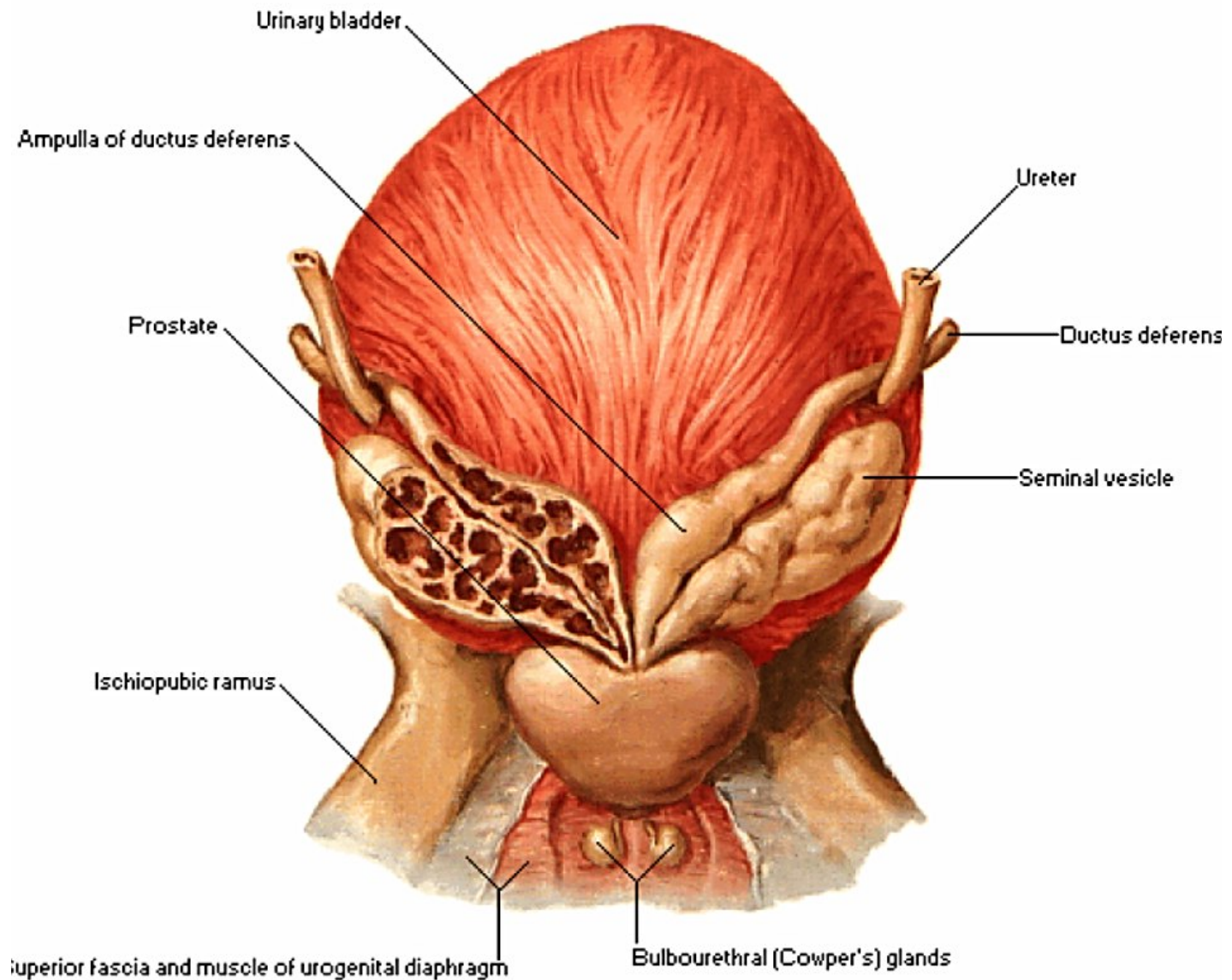

Prostatic part of urethra in men



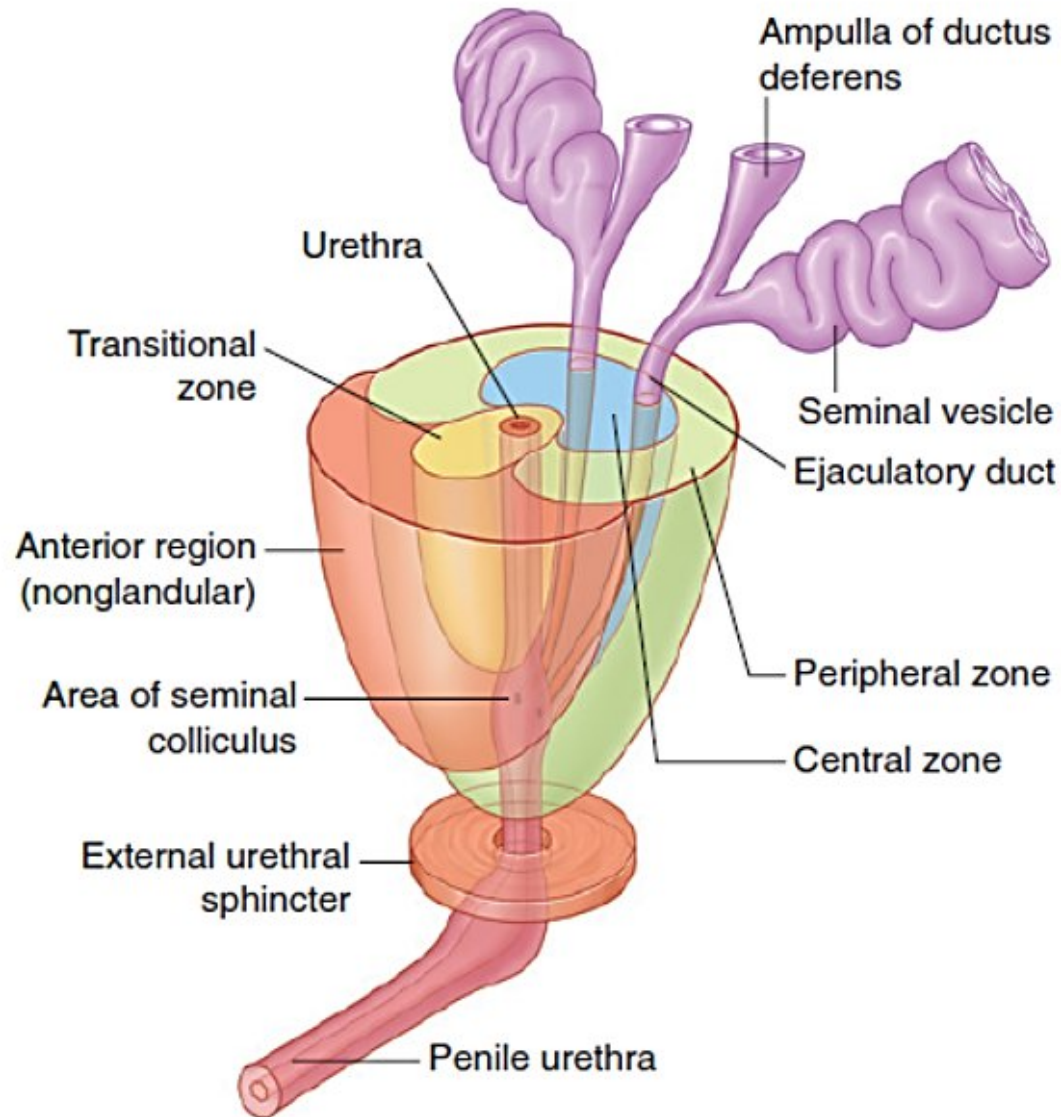

Prostatic part of urethra in men



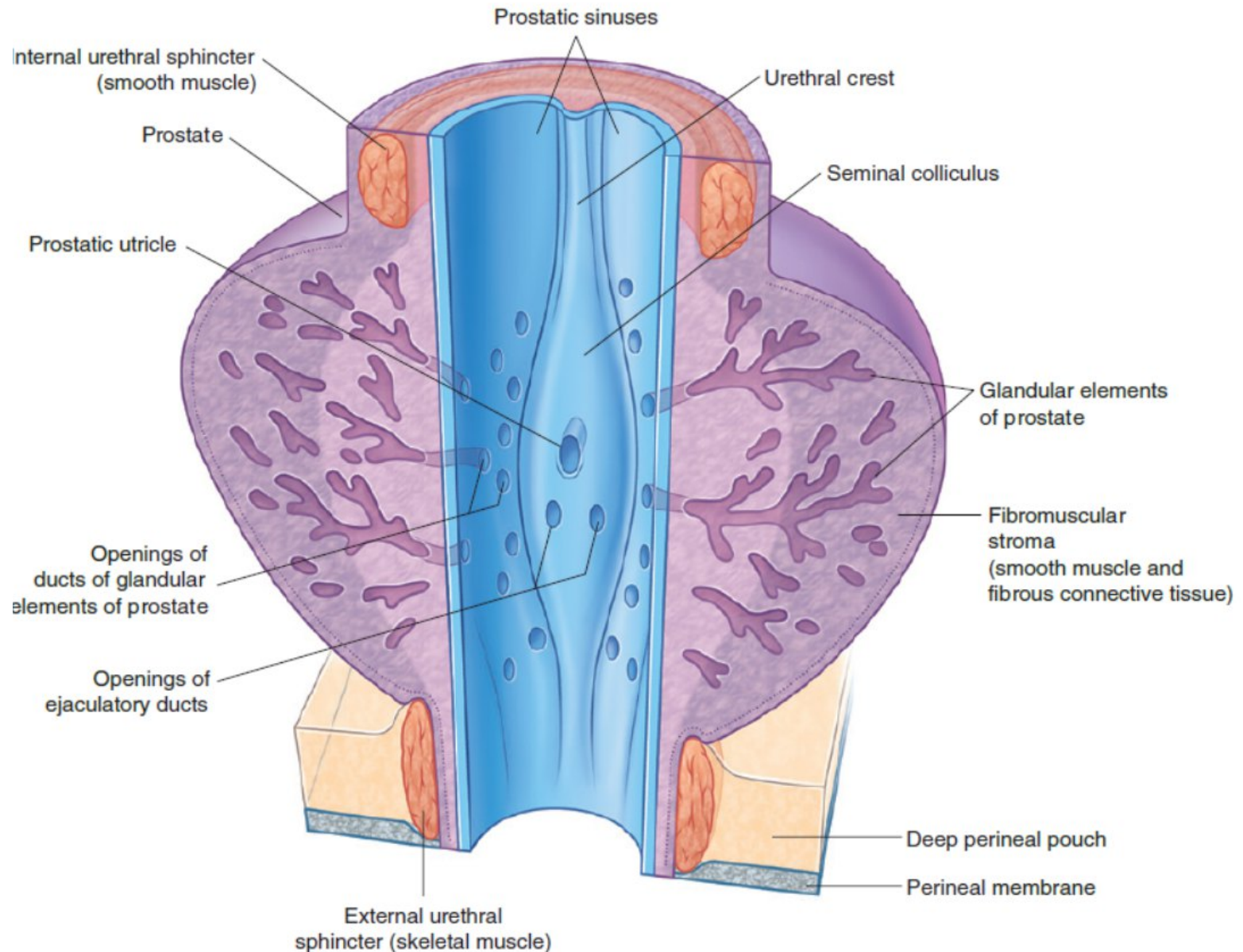

Erectile tissues of Penis

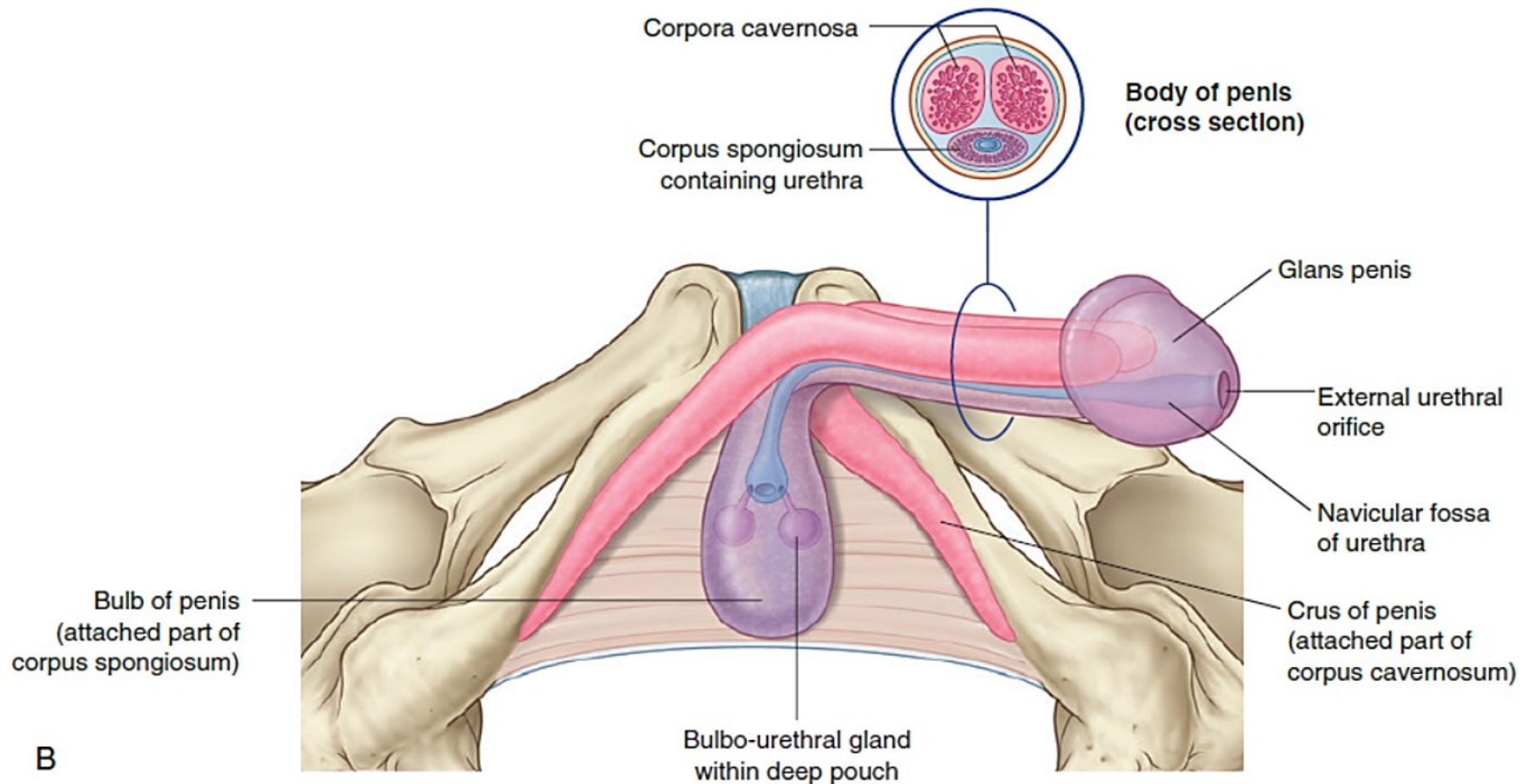

Penis

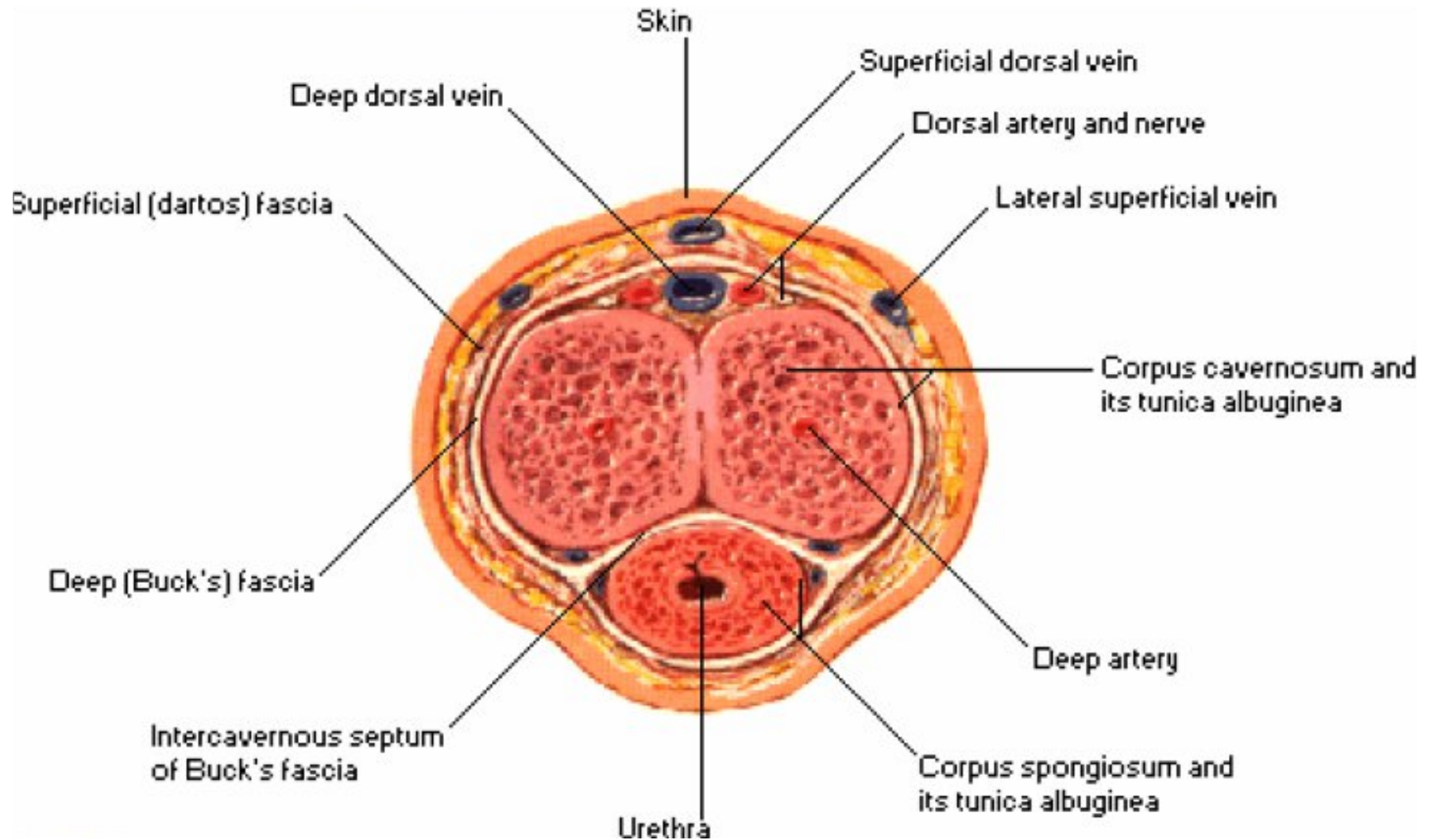

Pelvic Viscera and Perineum of Female

Midsagittal Section



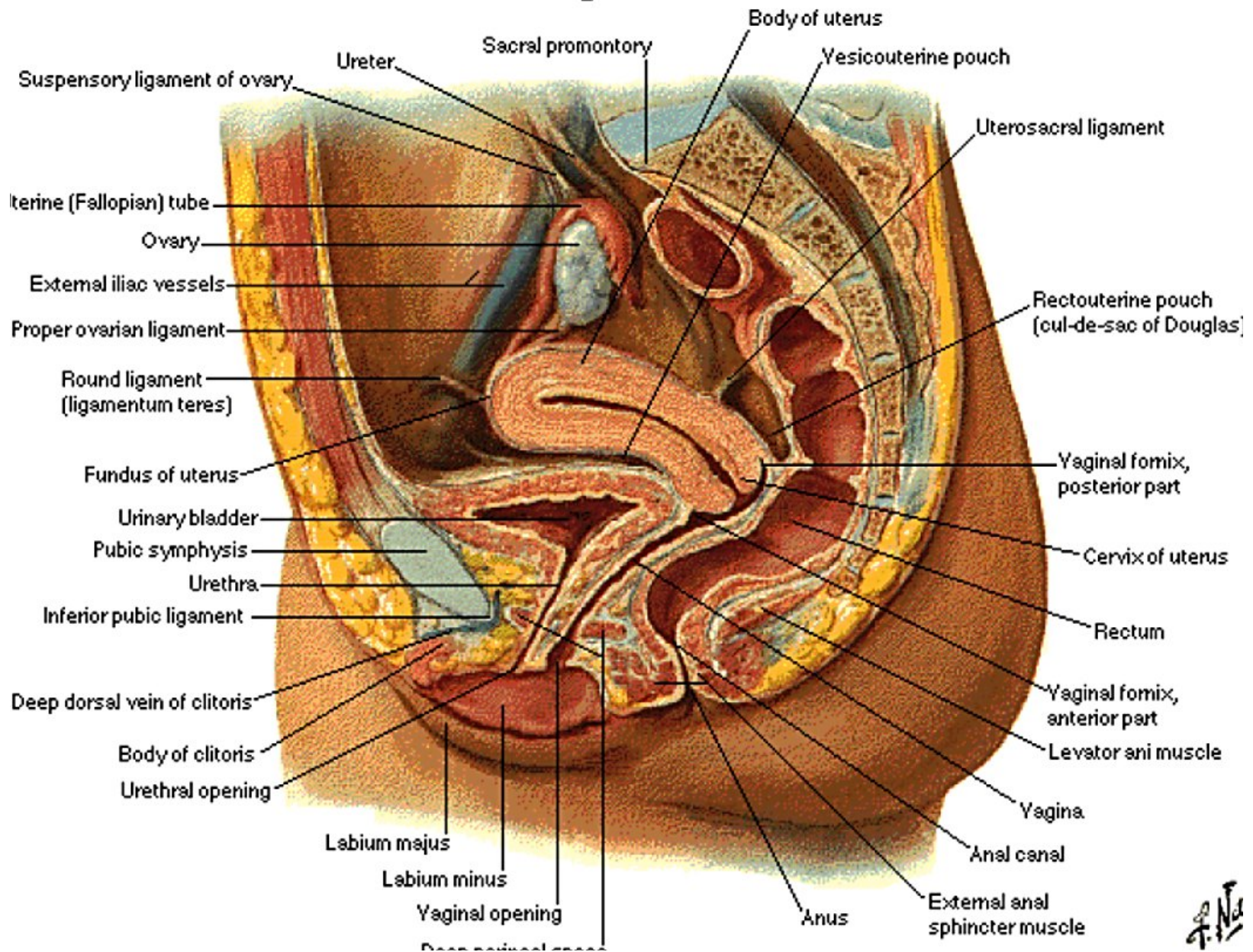

Urethra in female



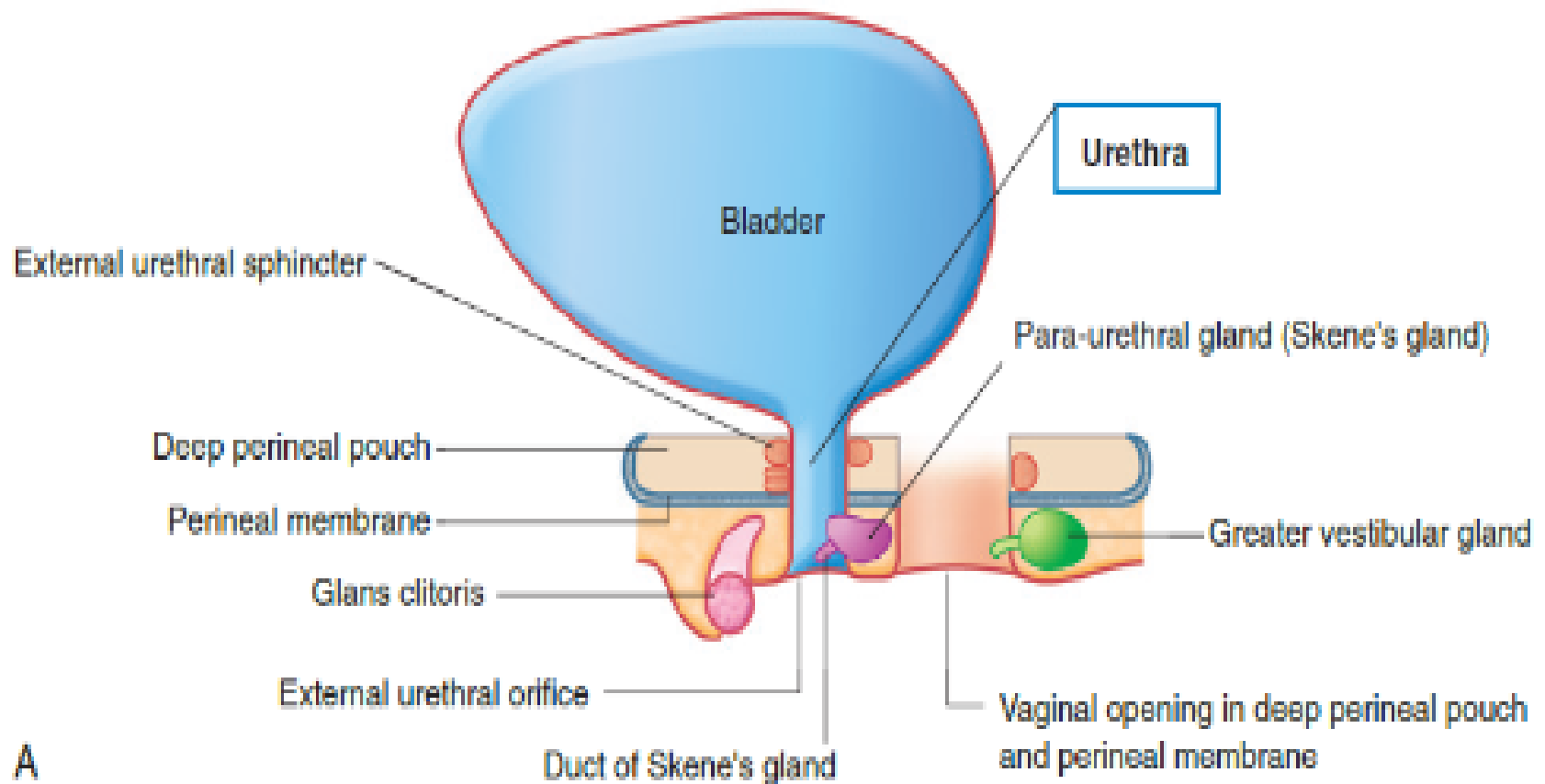

A



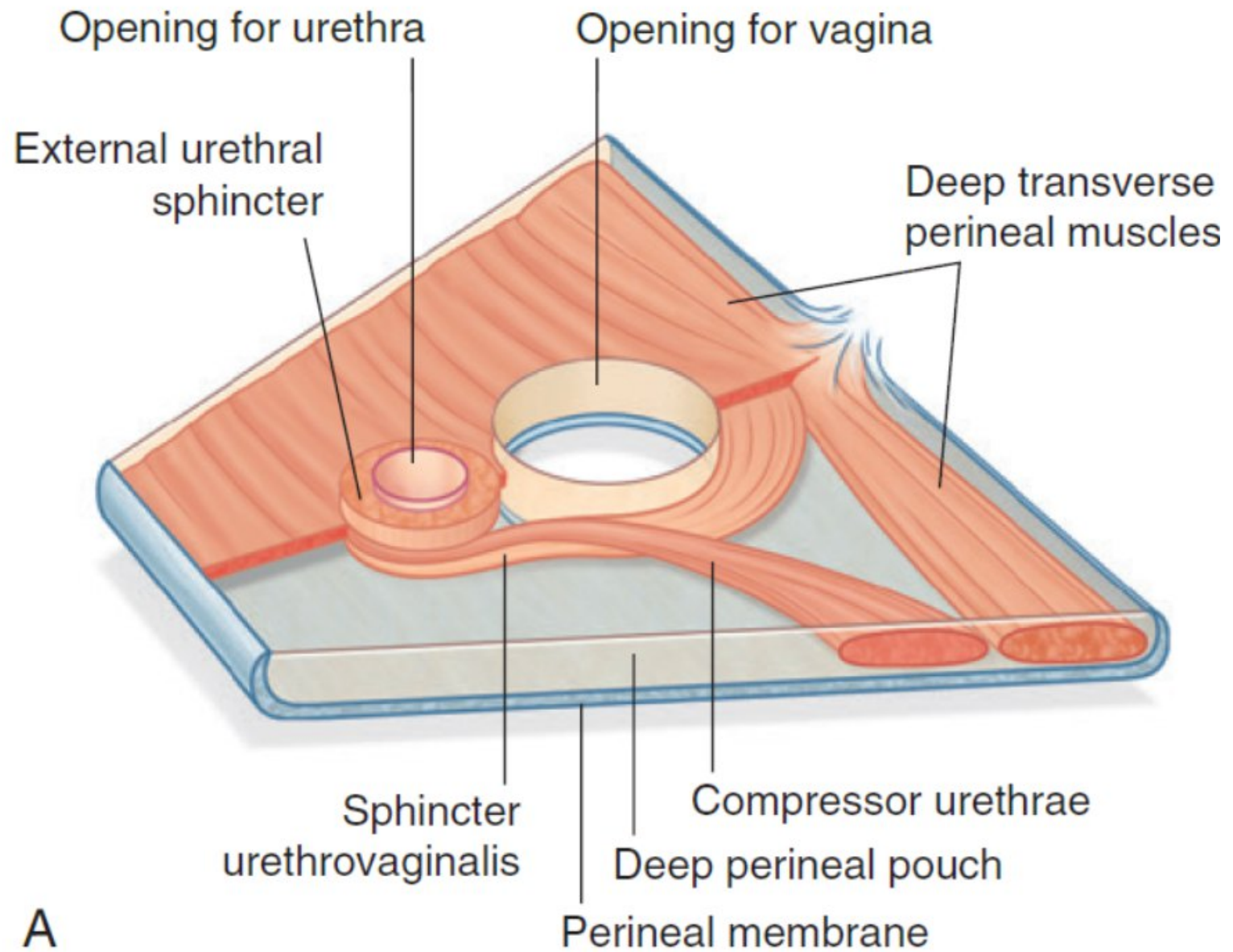

Reproductive system in women

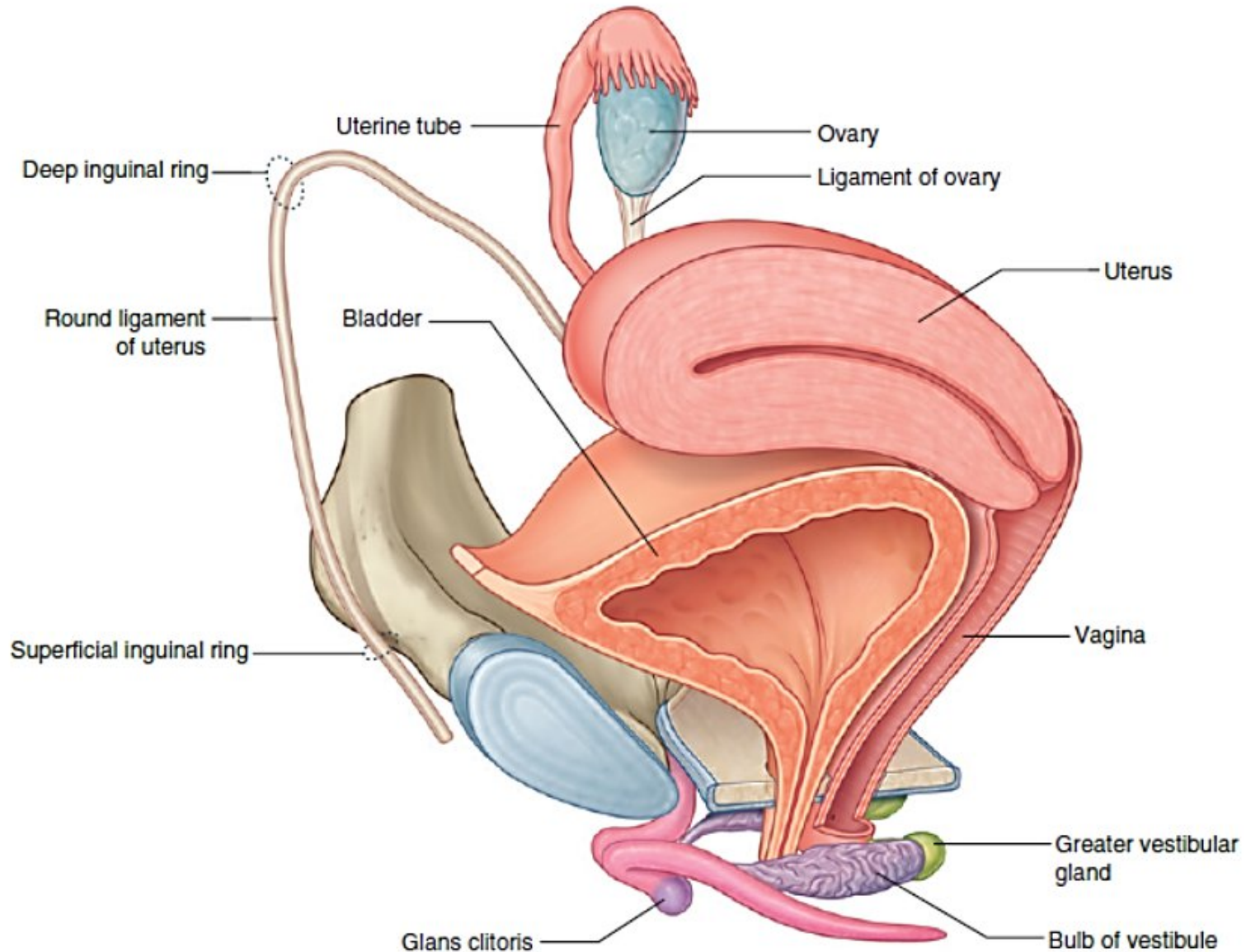

Uterus



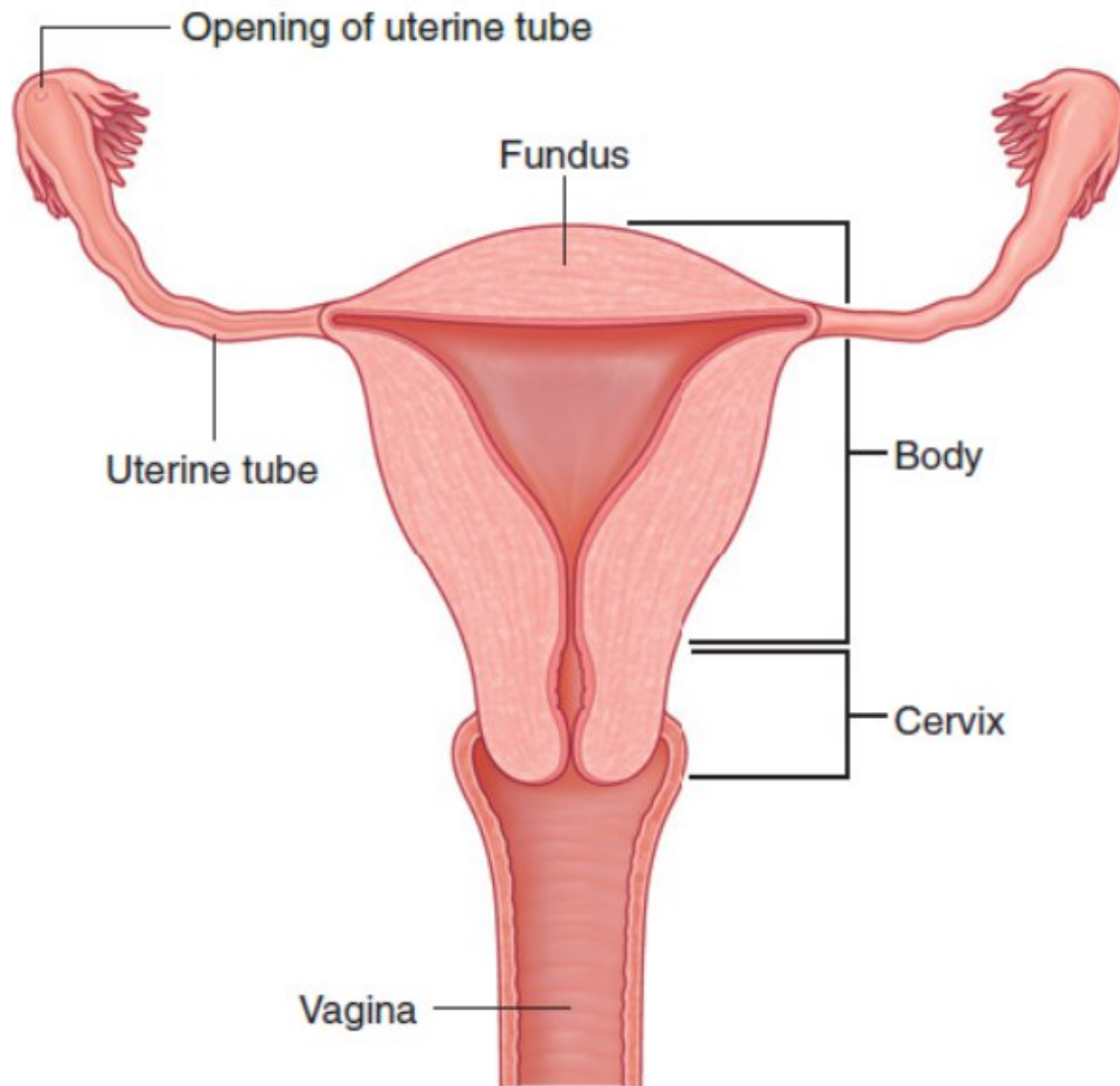

Uterus

Posterior View

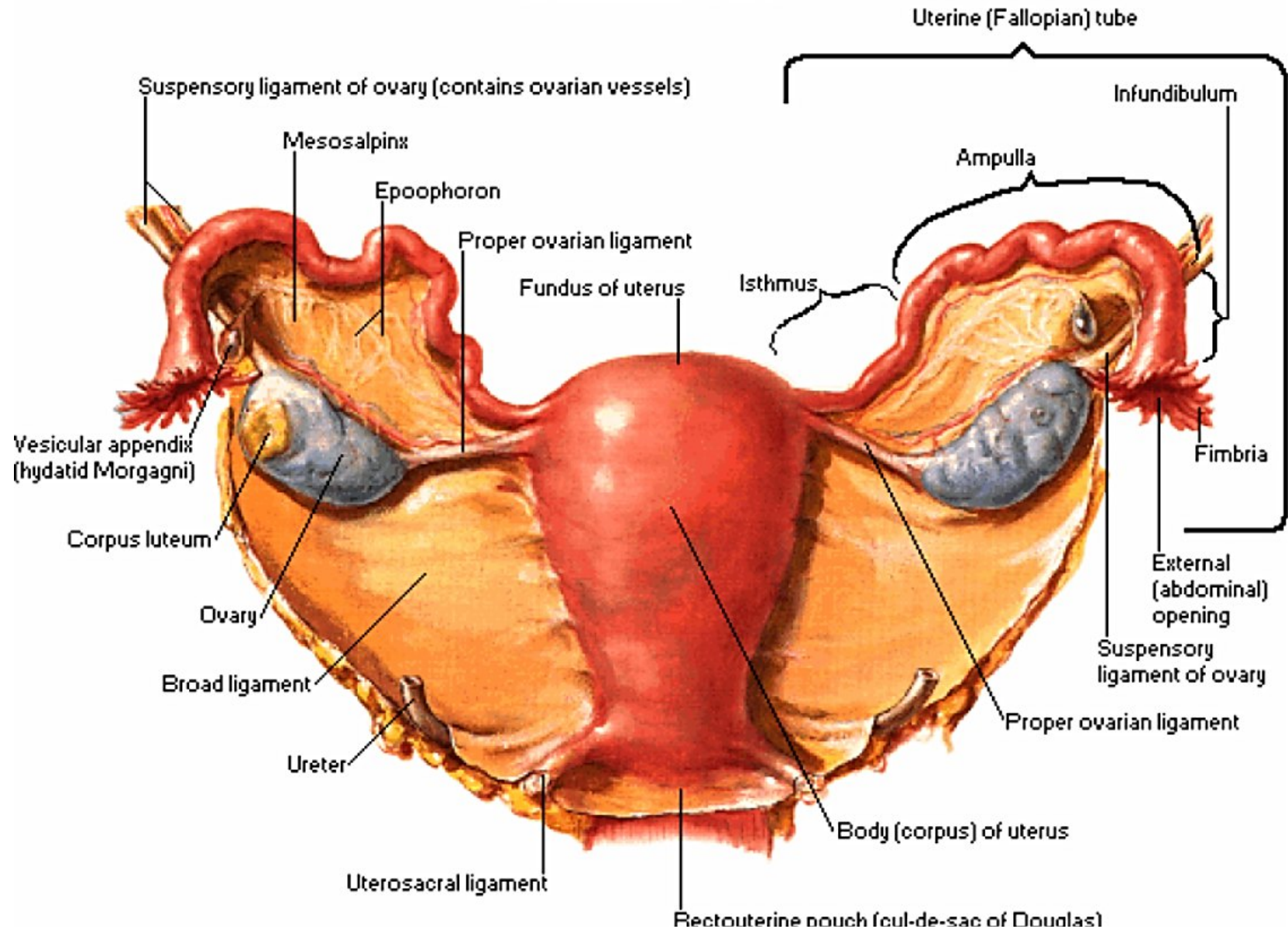

Uterus

Frontal Section

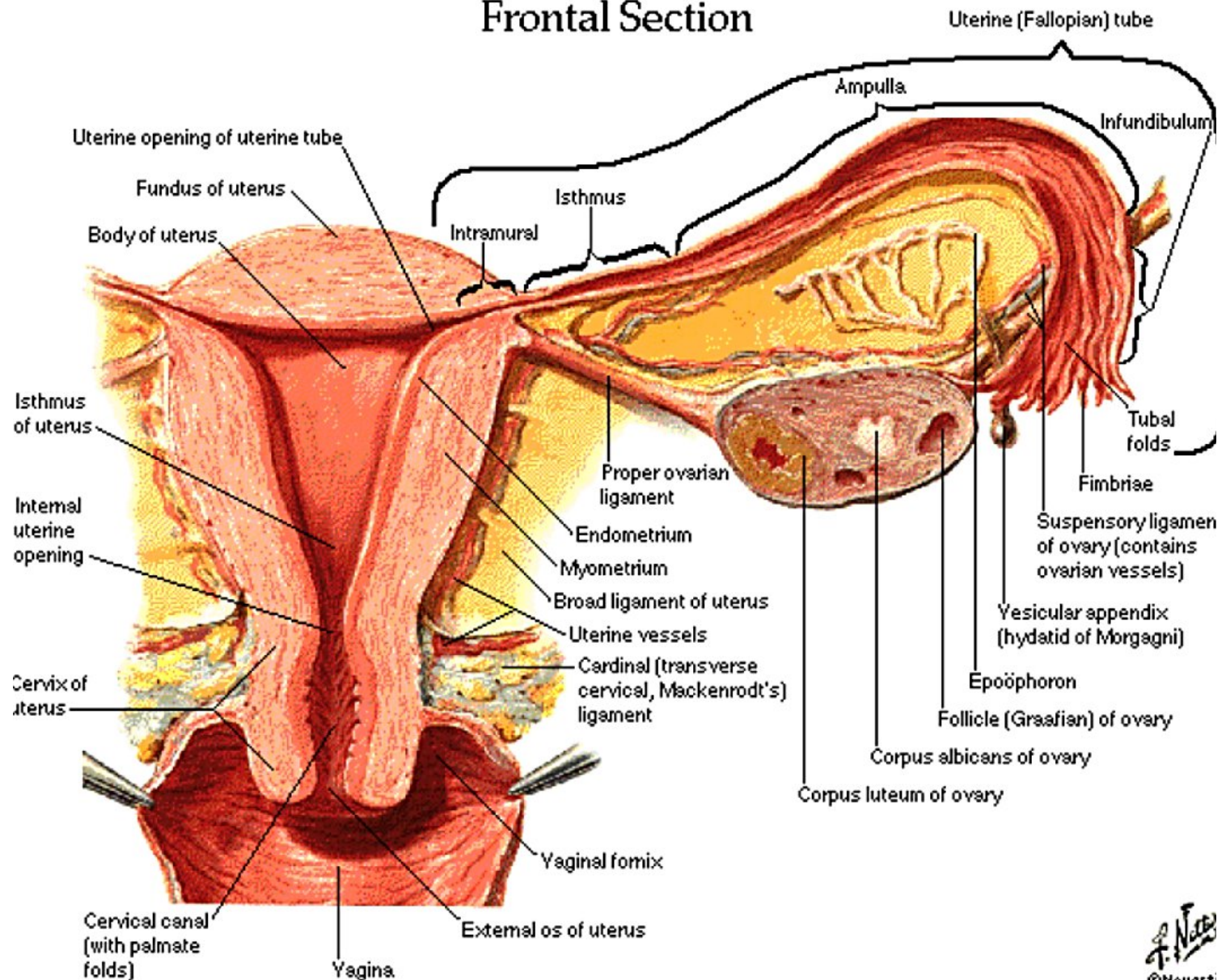

Ovary

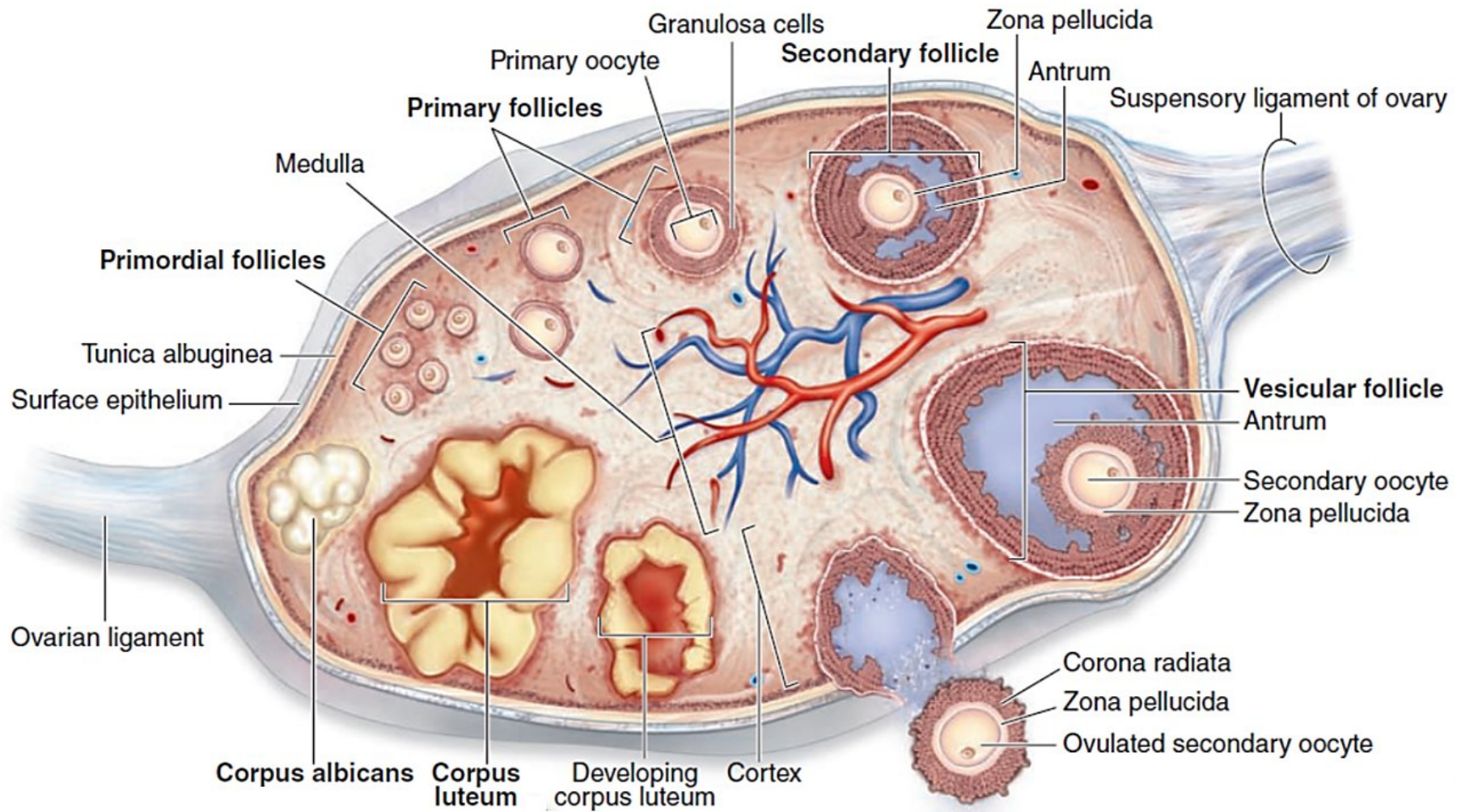

Cervix

Frontal Section



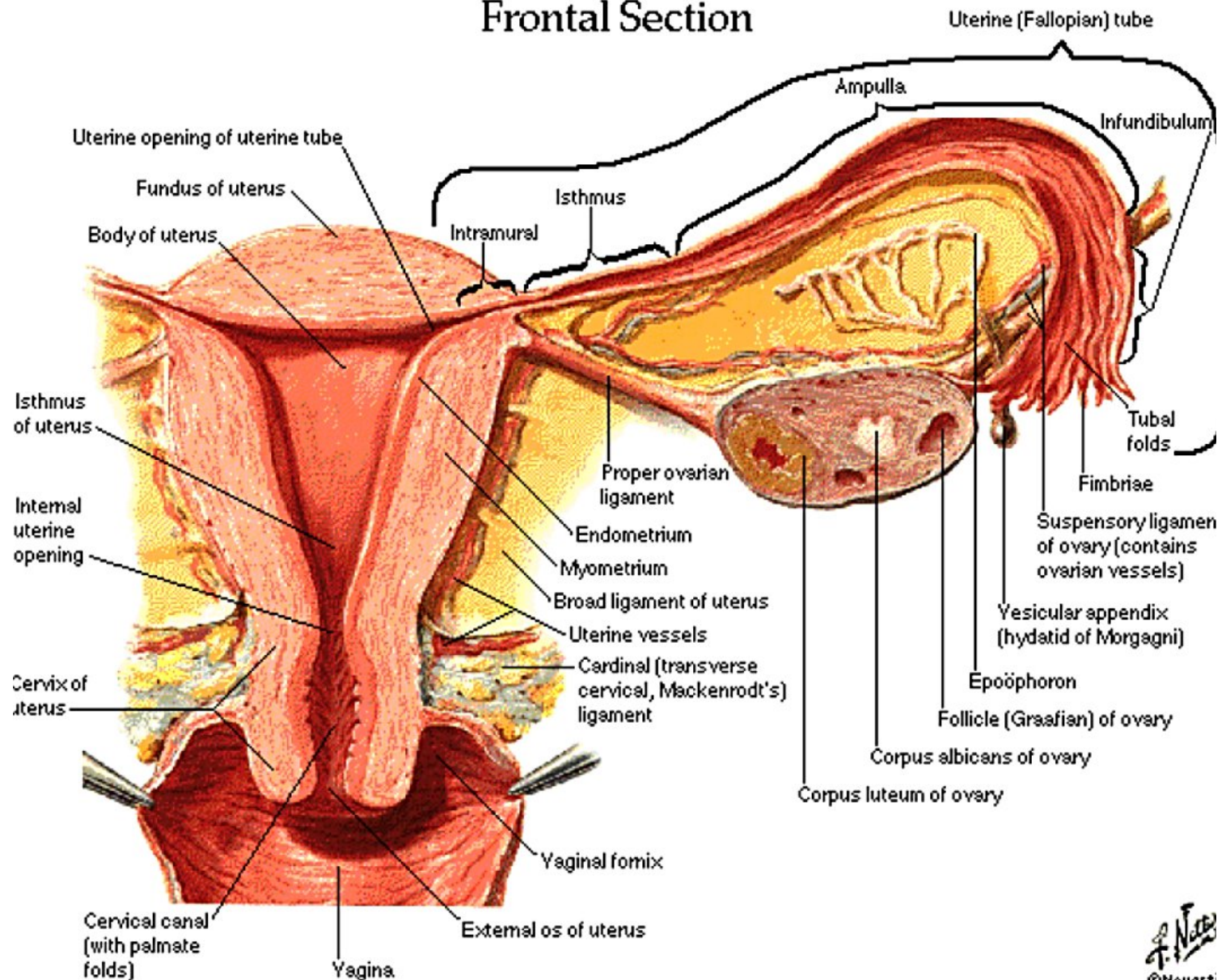

Vagina



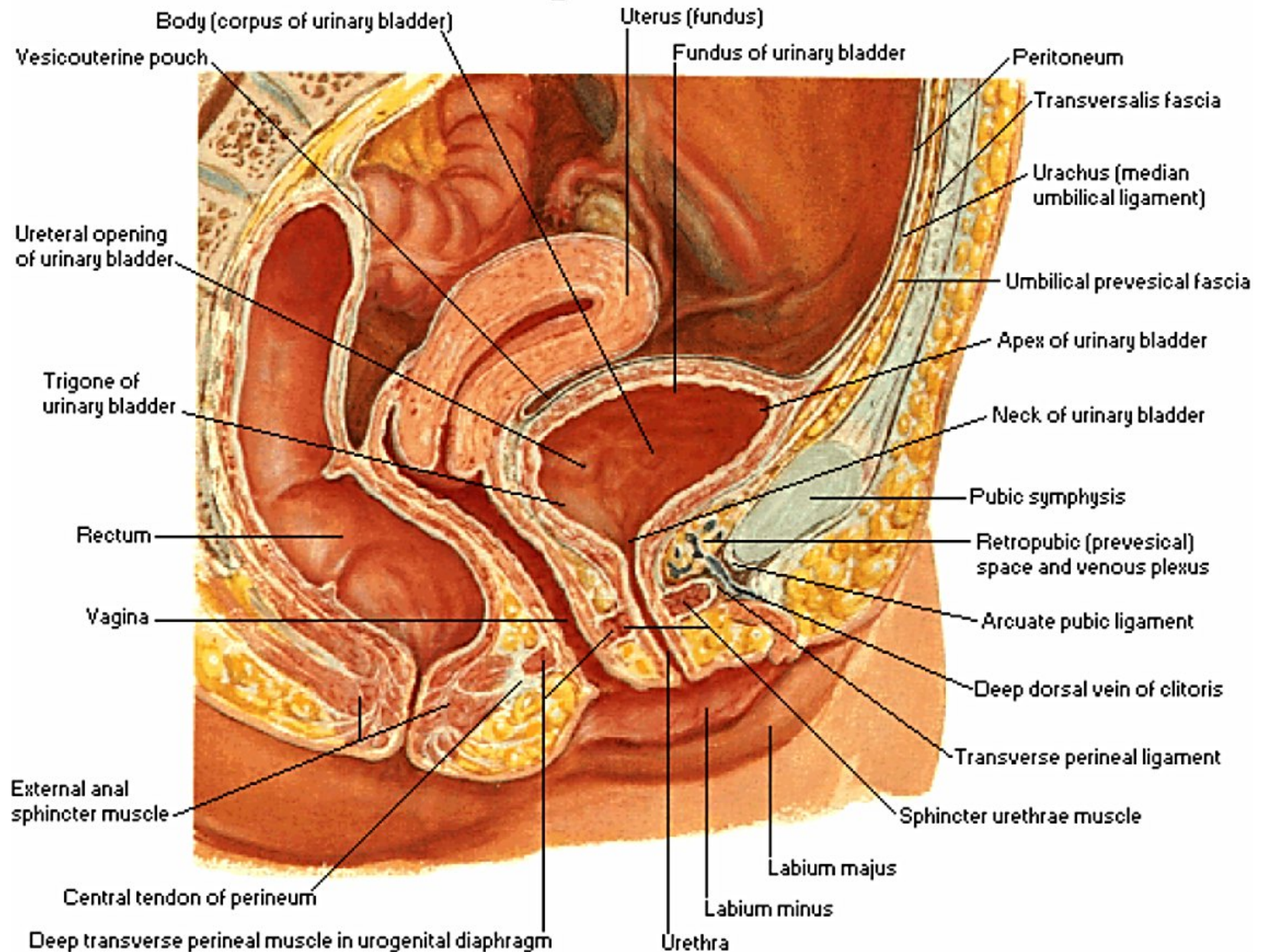

Erectile tissues of clitoris



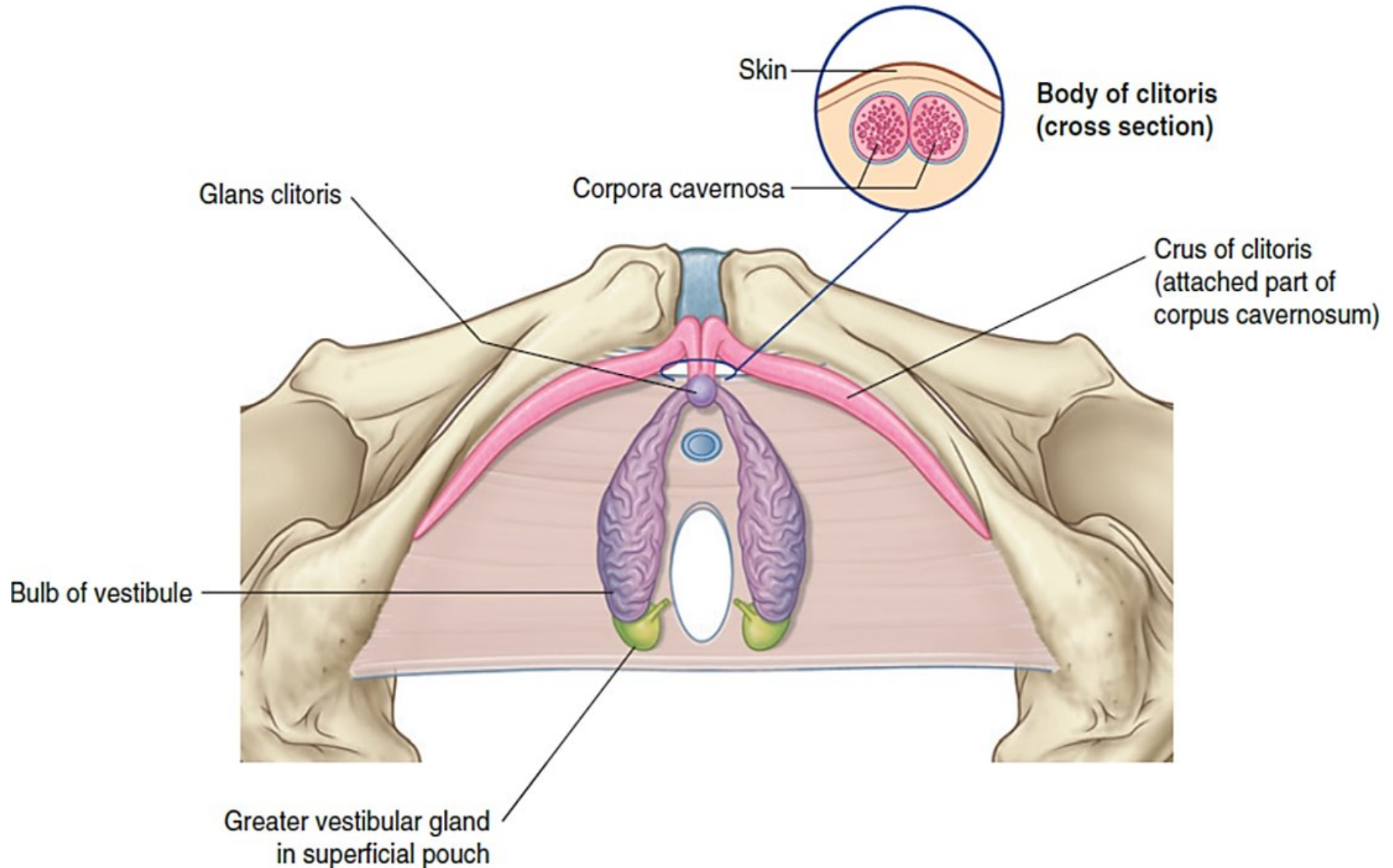

Perineum and External Genitalia of Female



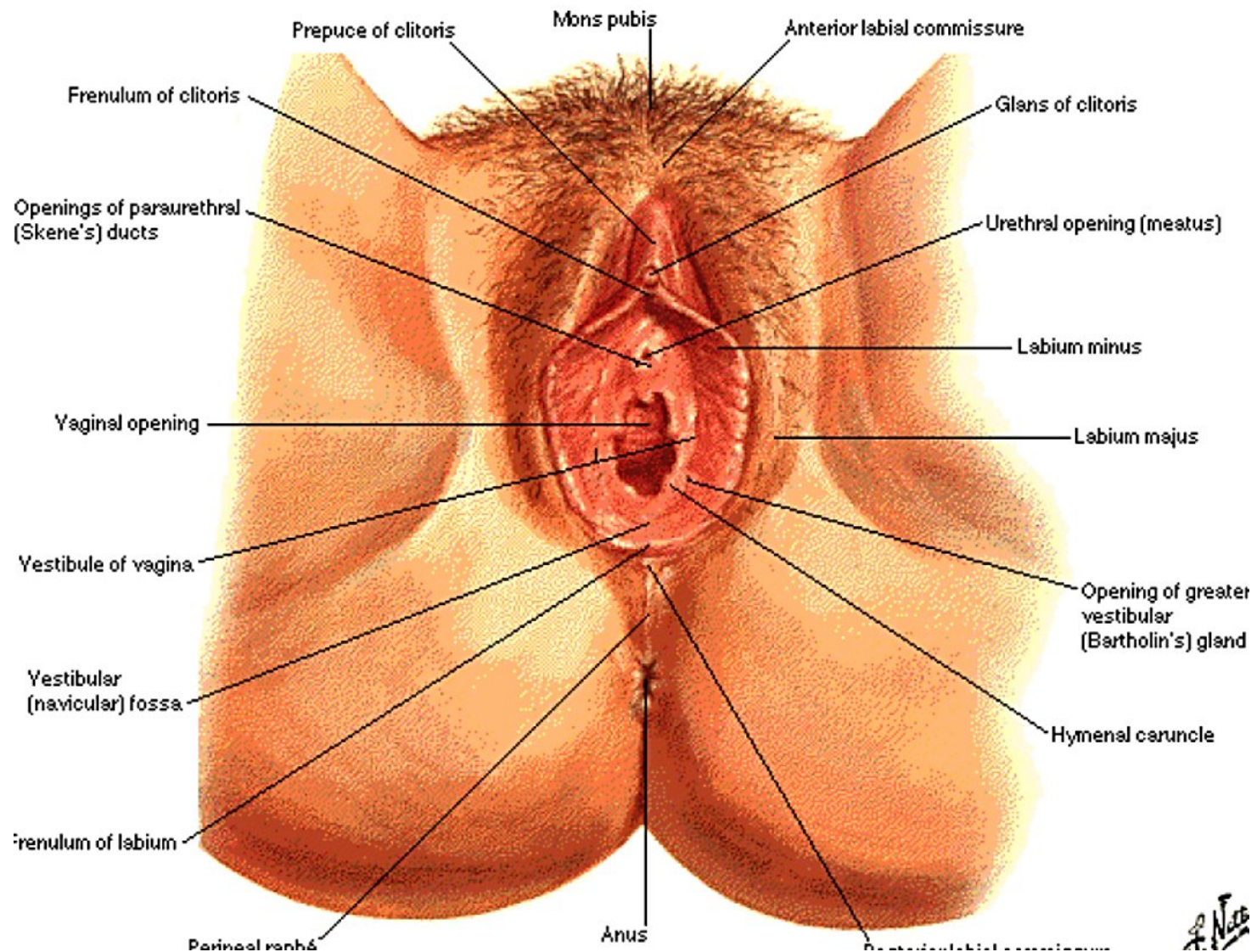

A. N. S.

